

PennHIP Report

Referring Veterinarian: Dr Brian Keller	Clinic Name: Countryside Veterinary Clinic (WI)
Email: countrysidevet@frontiernet.net	Clinic Address: 1231 N Knowles Ave New Richmond, WI 54017
	Phone: (715) 246-5606
	Fax: (715) 246-9256

Patient Information

Client: Rasmussen, Brianna	Tattoo Num:
Patient Name: Vega	Patient ID: 16357Vega
Reg. Name: Vega of the Kinni	Registration Num:
PennHIP Num: 169370	Microchip Num: 933000320517923
Species: Canine	Breed: GOLDDOODLE CROSS
Date of Birth: 19 Jul 2021	Age: 7 months
Sex: Female	Weight: 37 lbs/16.8 kgs
Date of Study: 21 Feb 2022	Date Submitted: 21 Feb 2022
Date of Report: 23 Feb 2022	

Findings

Distraction Index (DI): Right DI = 0.42, Left DI = 0.38.
 Osteoarthritis (OA): **No radiographic evidence of OA for either hip.**
 Cavitation/Other Findings: No cavitation present.

Interpretation

Distraction Index (DI): The laxity ranking is based on the hip with the greater laxity (larger DI). In this case the DI used is 0.42.

OA Risk Category: The DI is between 0.31 and 0.49. This patient is at mild risk for hip OA.

Distraction Index Chart:



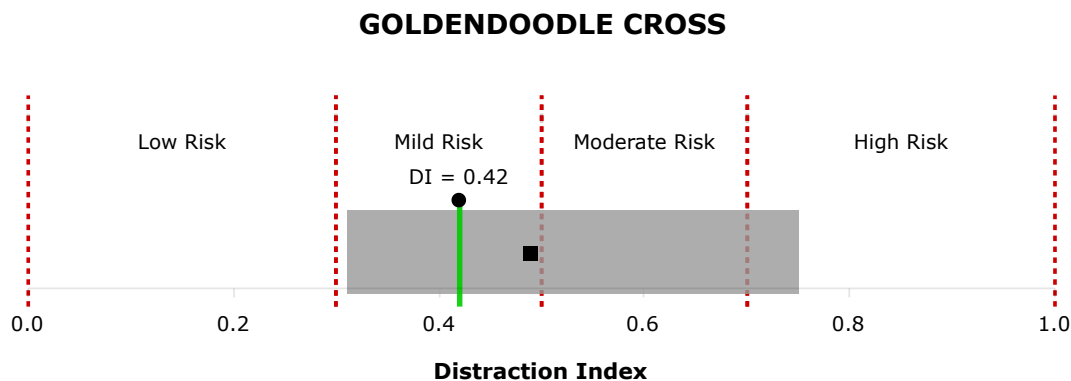

BREED STATISTICS: This interpretation is based on a cross-section of 2609 canine patients of the GOLDDOODLE CROSS breed in the AIS PennHIP database. The gray strip represents the central 90% range of DIs (0.31 - 0.75) for the breed. The breed average DI is 0.49 (solid square). The patient DI is the solid circle (0.42).

SUMMARY: The degree of laxity (DI = 0.42) falls within the central 90% range of DIs for the breed. This amount of hip laxity places the hip at a mild risk to develop hip OA. **No radiographic evidence of OA for either hip.**