

PennHIP Report

Referring Veterinarian: Dr Brian Keller

Email: countrysidvet@frontiernet.net

Clinic Name: Countryside Veterinary Clinic (WI)

Clinic Address: 1231 N Knowles Ave
New Richmond, WI 54017

Phone: (715) 246-5606

Fax: (715) 246-9256

Patient Information

Client: Rasmussen, Brianna/Adam

Patient Name: Nessie

Reg. Name: Nessie of the Kinni

PennHIP Num: 184916

Species: Canine

Date of Birth: 21 May 2022

Sex: Female

Date of Study: 10 Feb 2023

Date of Report: 12 Feb 2023

Tattoo Num:

Patient ID: 16357Nessie

Registration Num: MB08194501

Microchip Num: 985113006569732

Breed: GOLDENDOODLE CROSS

Age: 9 months

Weight: 47.2 lbs/21.4 kgs

Date Submitted: 11 Feb 2023

Findings

Distraction Index (DI): Right DI = 0.34, Left DI = 0.38.

Osteoarthritis (OA): **No radiographic evidence of OA for either hip.**

Cavitation/Other Findings: No cavitation present.

Interpretation

Distraction Index (DI): The laxity ranking is based on the hip with the greater laxity (larger DI). In this case the DI used is 0.38.

OA Risk Category: The DI is between 0.31 and 0.49. This patient is at mild risk for hip OA.

Distraction Index Chart:



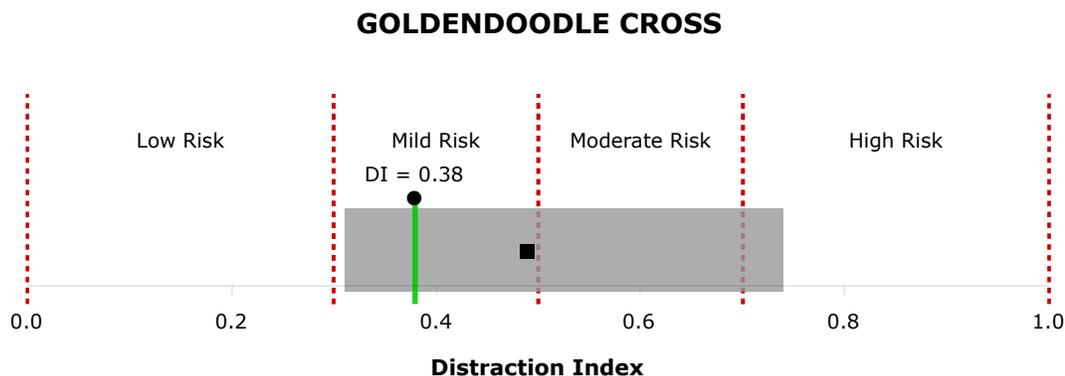

BREED STATISTICS: This interpretation is based on a cross-section of 3156 canine patients of the GOLDENDOODLE CROSS breed in the AIS PennHIP database. The gray strip represents the central 90% range of DIs (0.31 - 0.74) for the breed. The breed average DI is 0.49 (solid square). The patient DI is the solid circle (0.38).

SUMMARY: The degree of laxity (DI = 0.38) falls within the central 90% range of DIs for the breed. This amount of hip laxity places the hip at a mild risk to develop hip OA. **No radiographic evidence of OA for either hip.**

